

Informe de prueba

Animal: Gato

Secuencia No.: 2 No. de muestra: 4390

Nombre: LOKI

Maestro: DR. EDWIN DUENAS

Sexo: Masculino

Edad: 9 años

Tipo de muestra: Sangre completa

Test Hora: 2025-04-19 11:49

Item	Resultado	Referencia	Nota
WBC	11.1 $10^9/L$	5.5-19.5	
LYM#	1.7 $10^9/L$	0.8-7	
MID#	0.71 $10^9/L$	0-1.9	
GRA#	8.69 $10^9/L$	2.1-15	
LYM%	15.3 %	12-45	
MID%	6.4 %	2-9	
GRA%	78.3 %	35-85	
RBC	7.2 $10^{12}/L$	4.6-10	
HGB	15.5 g/dL	9.3-15.3	H
MCHC	36.6 g/dL	30-38	
MCH	21.5 pg	13-21	H
MCV	58.8 fL	39-52	H
RDWCV	15.7 %	14-18	
RDWSD	41.5 fL	35-56	
HCT	42.4 %	28-49	
PLT	263 $10^9/L$	100-514	
MPV	7.4 fL	5-11.8	
PDW	12.8 fL	10-18	
PCT	0.194 %	0.1-0.5	
P-LCR	8.2 %	13-43	L



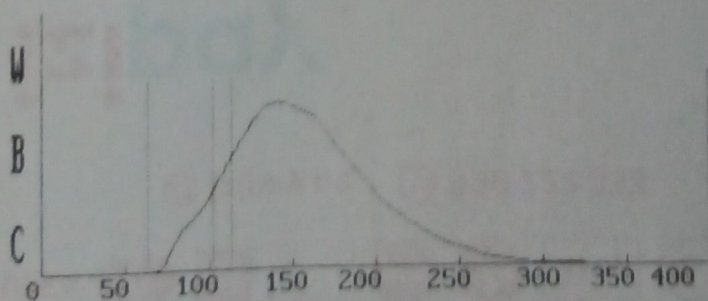

10mm/mV

10mm/mV

10mm/mV

2025-04-19 12:26:12

<< Conclusión >>



V3



V4



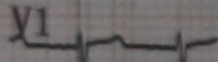

V5



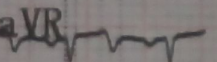

V6

25mm/s

ID : _____

Nombre: _____

Sexo : _____

Edad: _____

Talla : _____ cm

Peso: _____ kg

SIS : _____ mmHg

DIAS : _____ mmHg

HR [bpm] : 164

PR Interval [ms] : 111

P Duration [ms] : 120

QRS Duration [ms] : 42

T Duration [ms] : 68

 $\leq 0.12 \text{ seg}$

QT/QTc [ms] : 208/343

P/QRS/T Axis [deg] : -2.5/83.1/112.4

R(V5)/S(V1) [mV] : 0.00/0.20

R(V5)+S(V1) [mV] : 0.20

2,5 - 3,0 mV

Médico _____

QRS de bajo voltaje;

Eje eléctrico cardíaco normal;

Infarto antiguo lateral alto del miocardio;